スライドカンファレンス SC-4

乳腺

日本医科大学付属病院病理診断科
坂谷 貴司



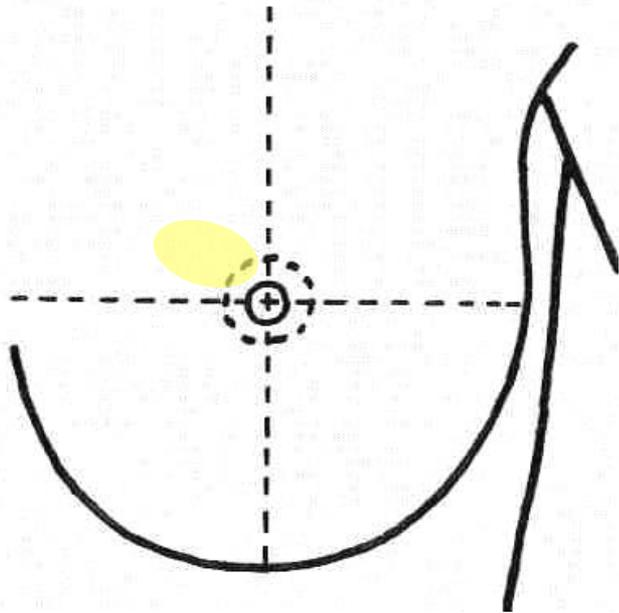

* 70歳 女性

* しこりを自覚

* 既往歴; 特記すべきことなし

* マンモグラフィー; 不整形腫瘍

* US; 13mm大 低エコー

* 左EA領域の病変に対して、
乳腺穿刺吸引細胞診施行

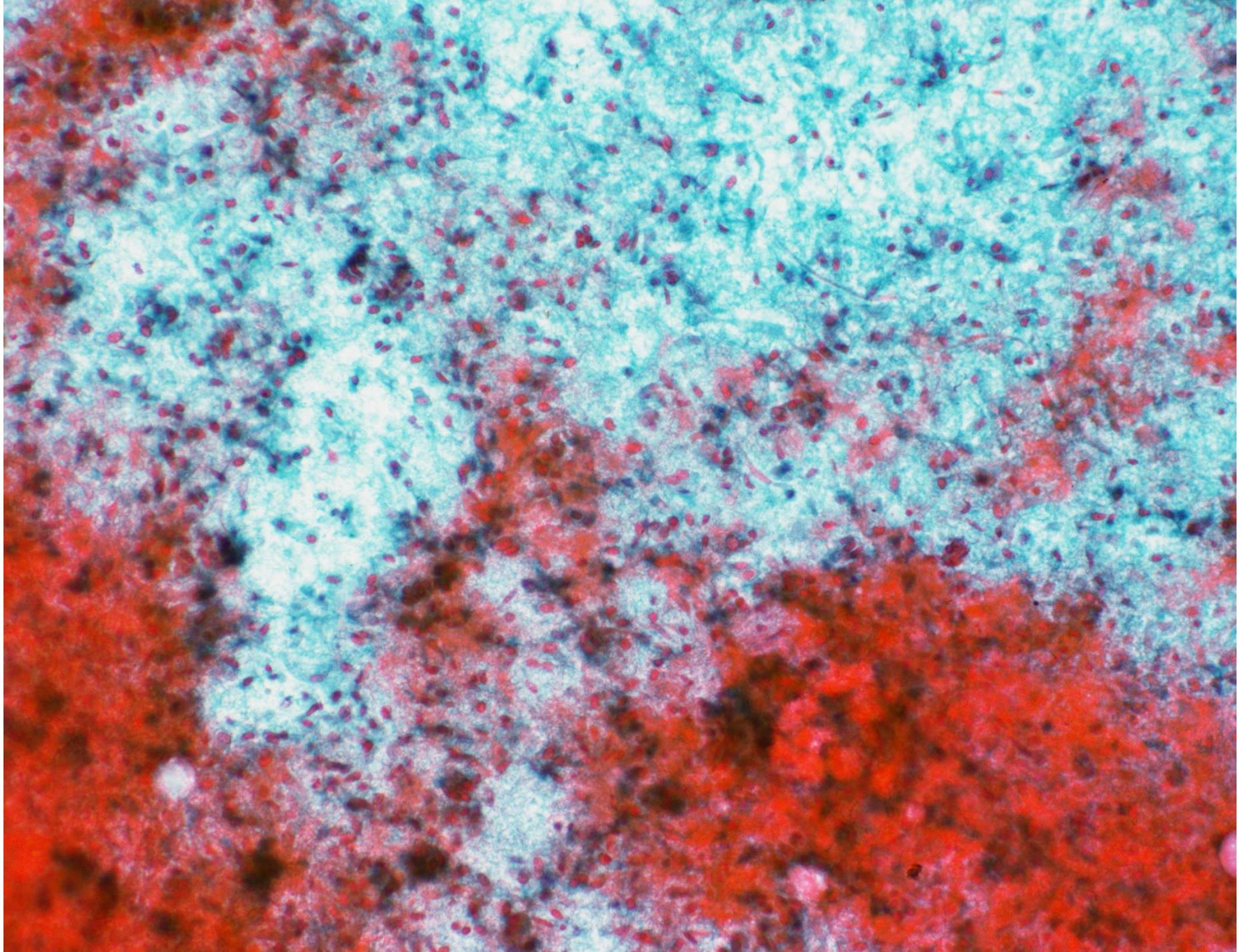

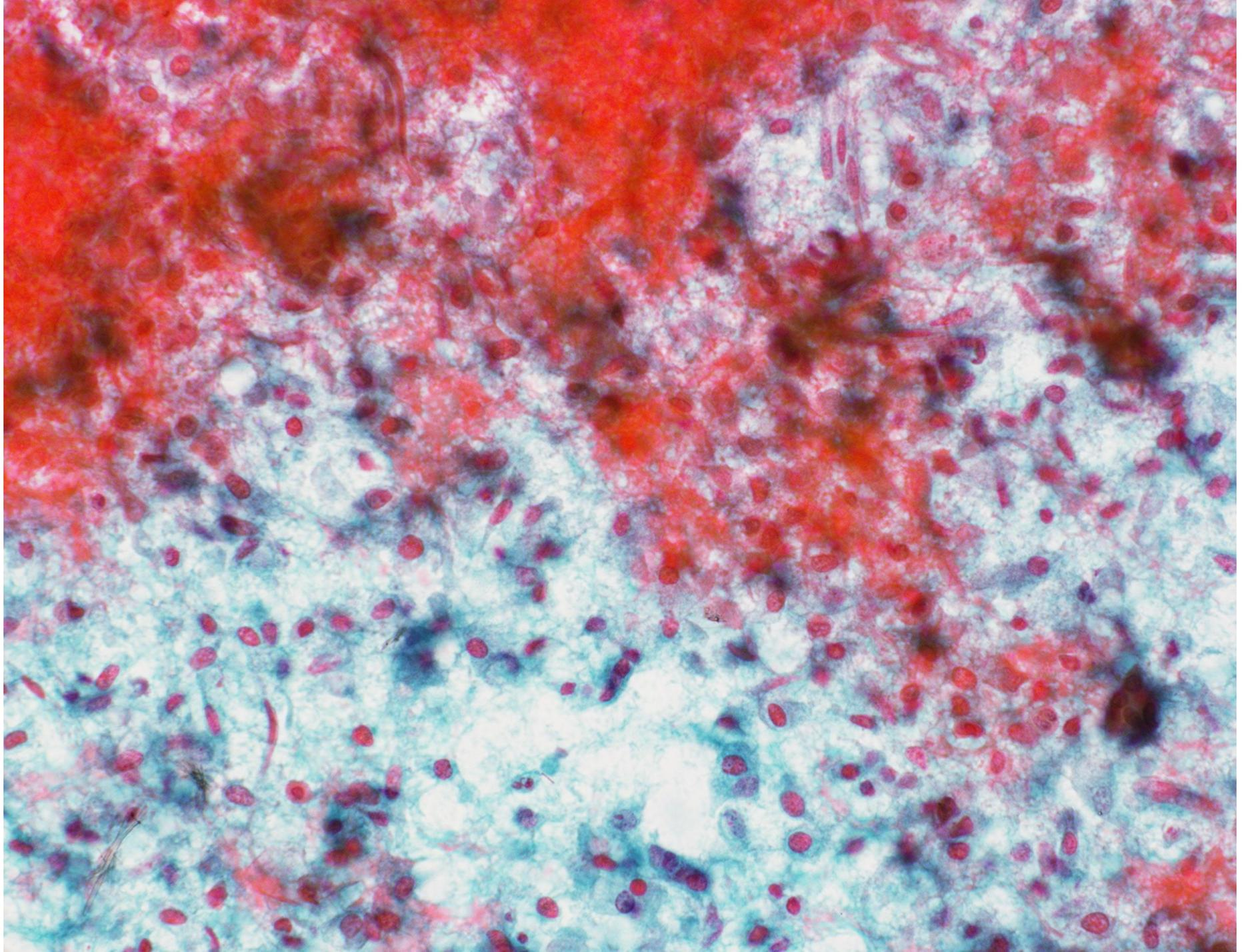

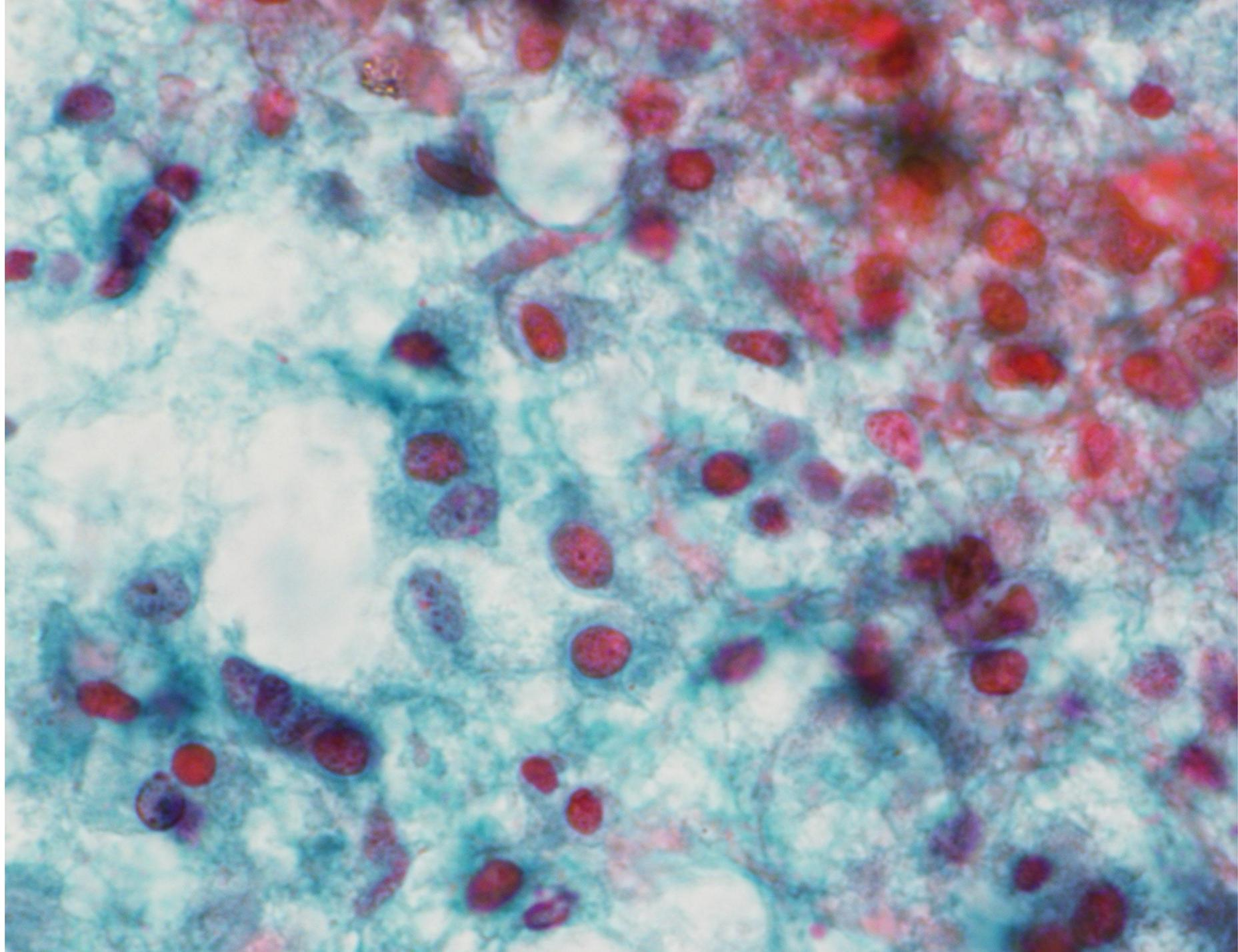

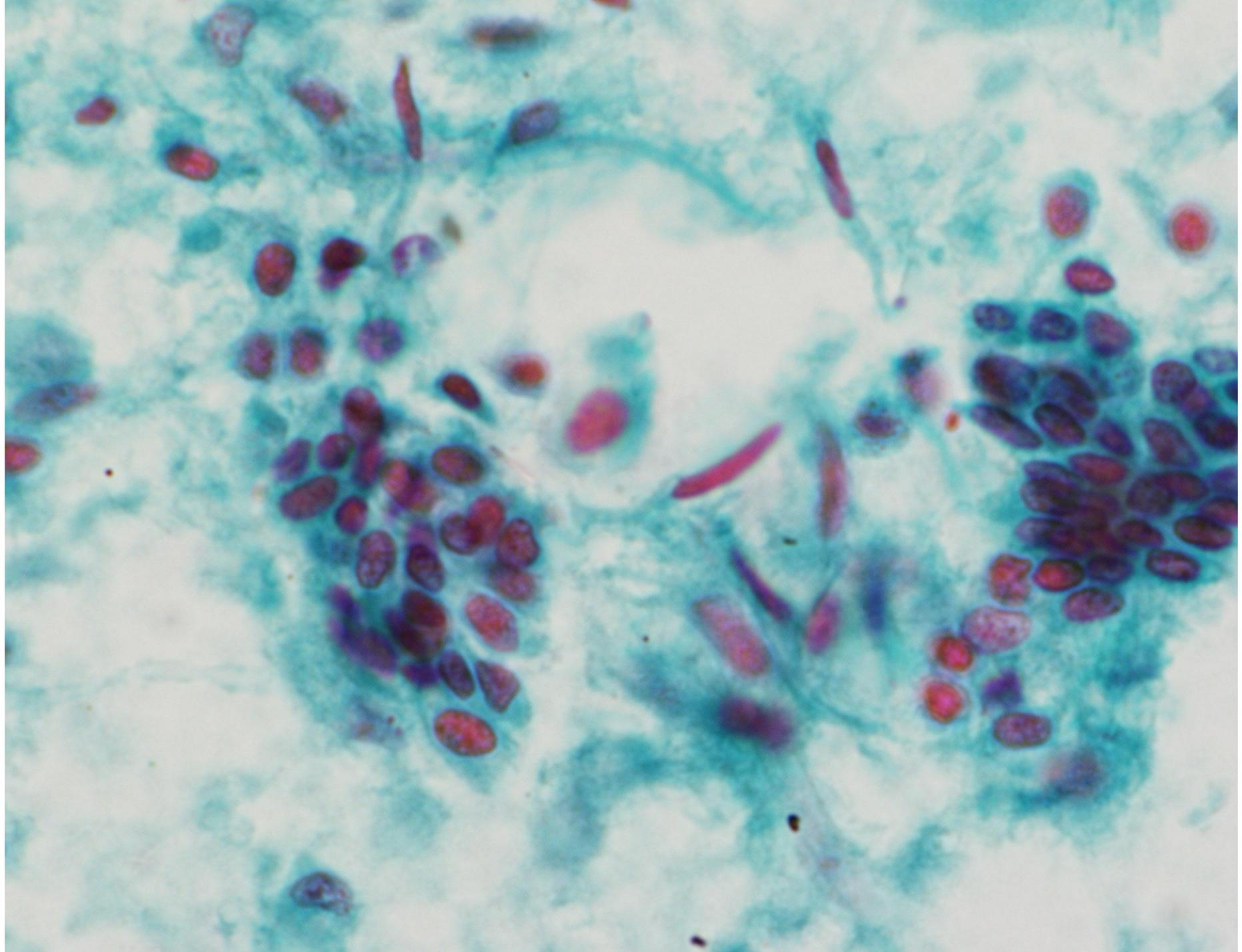

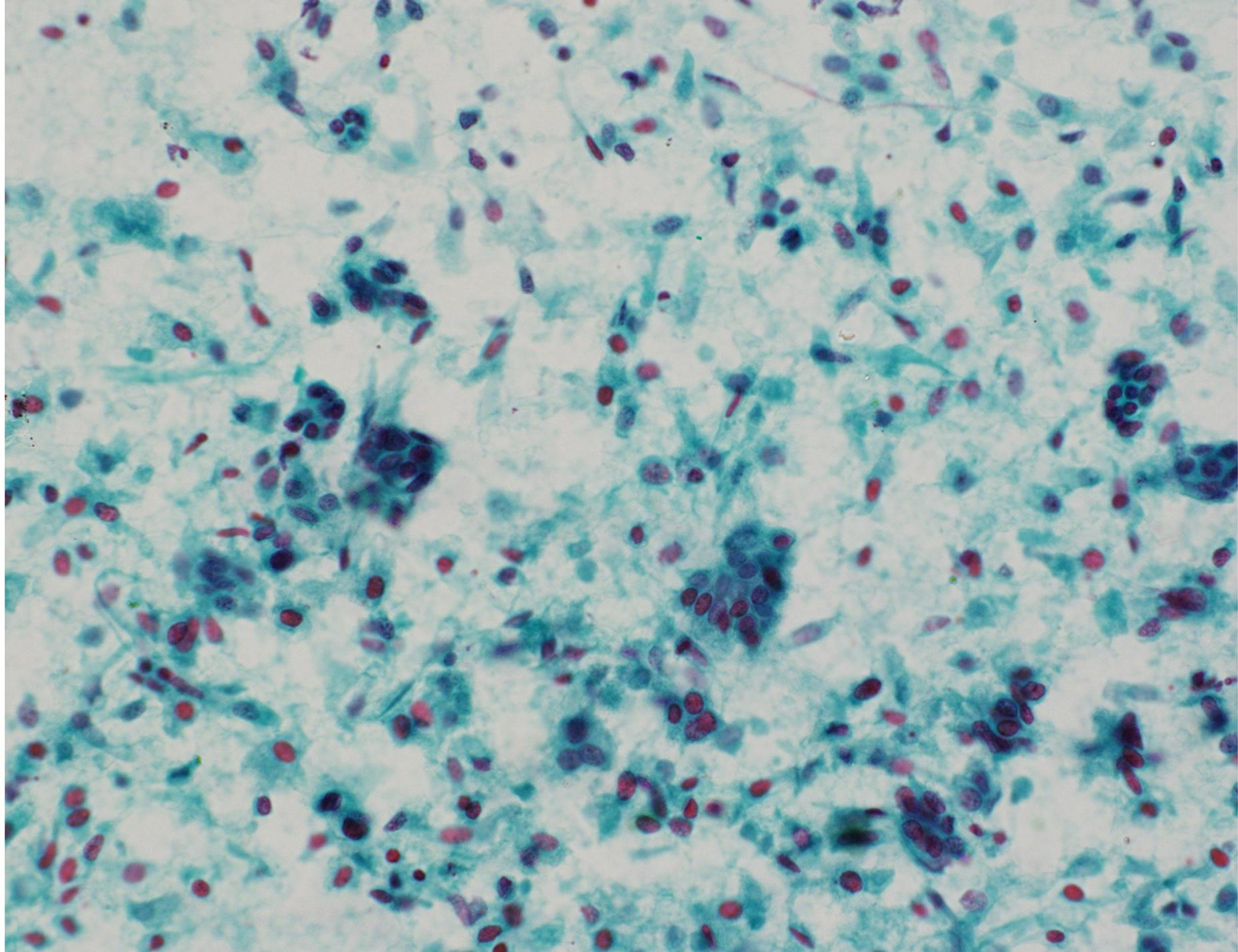

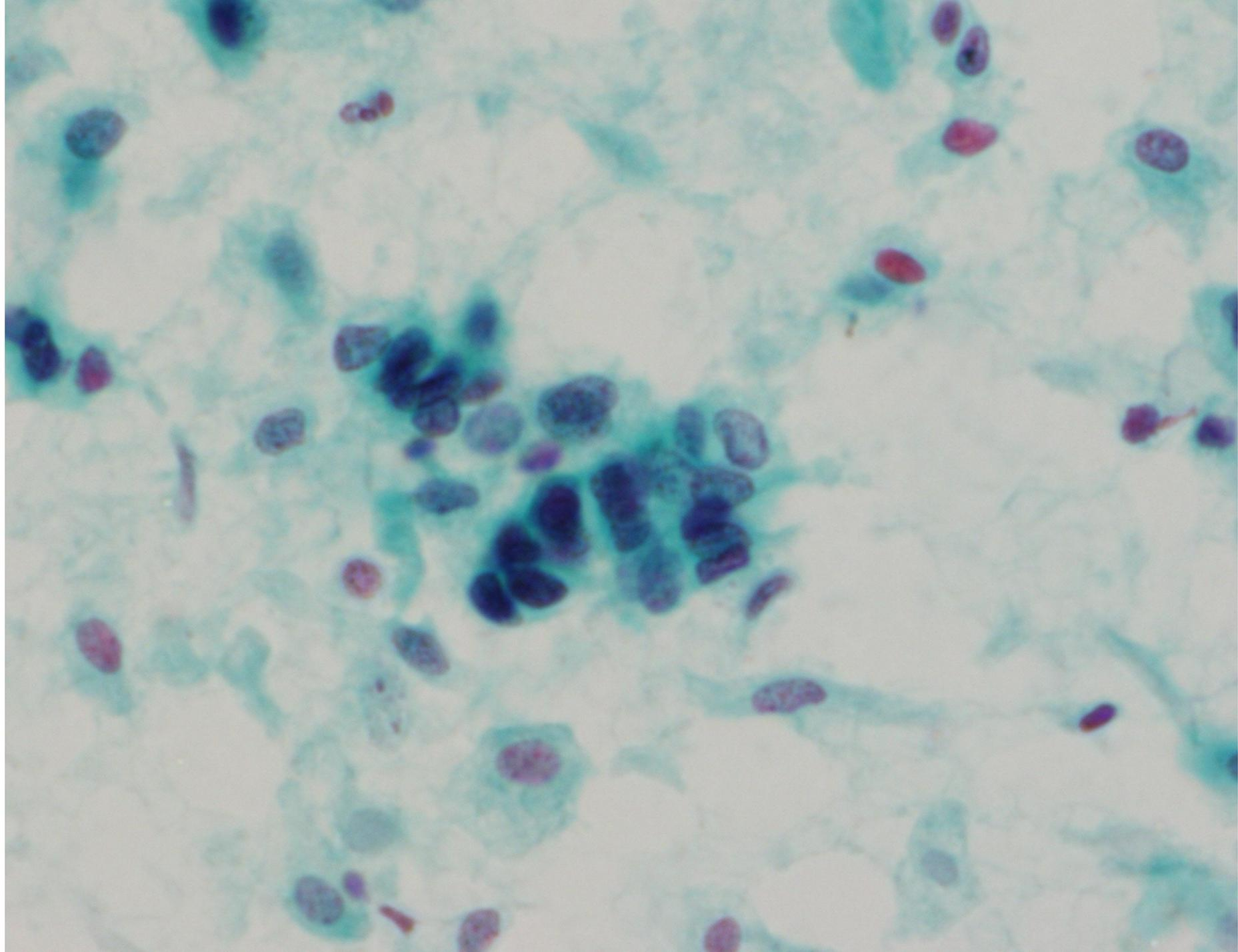

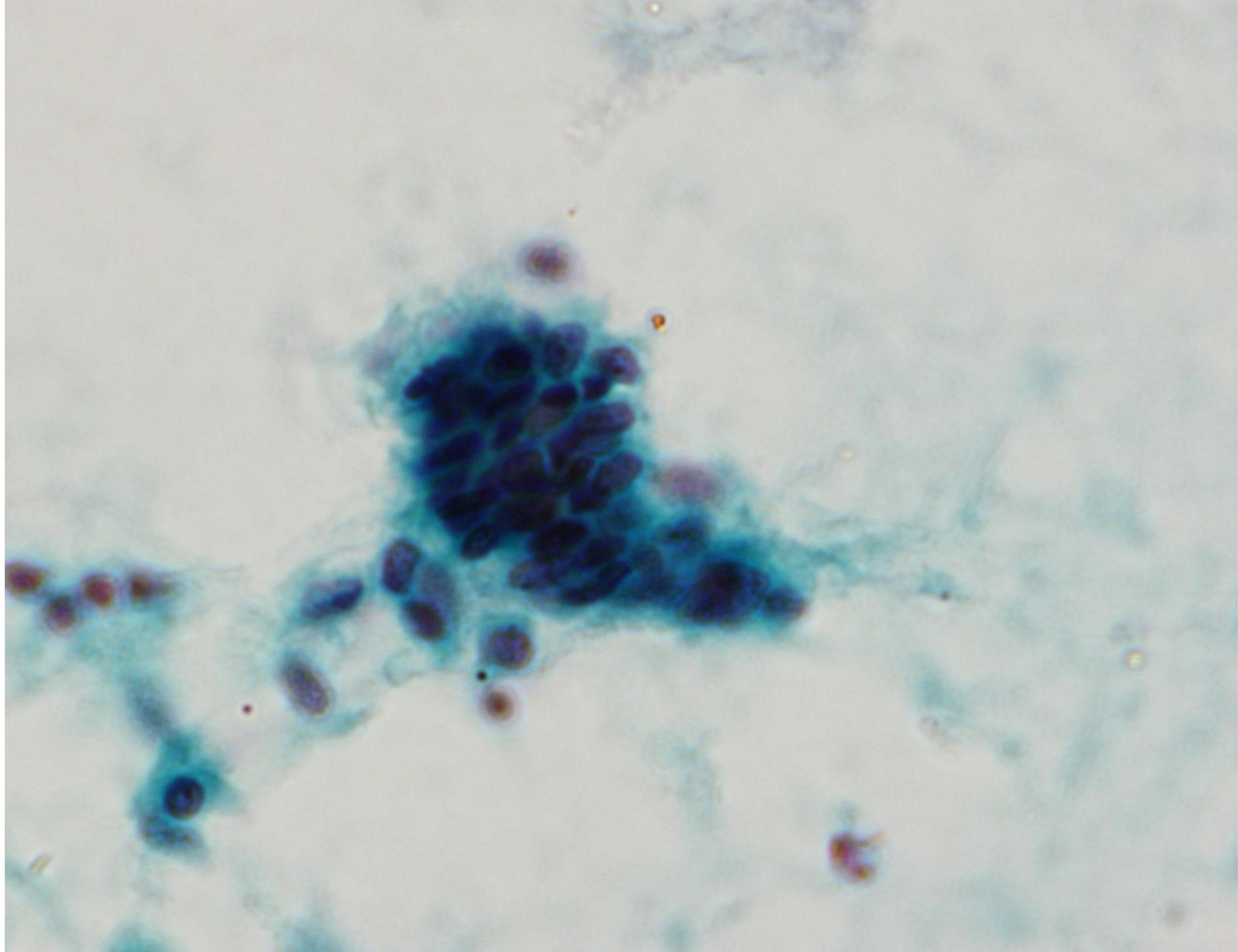

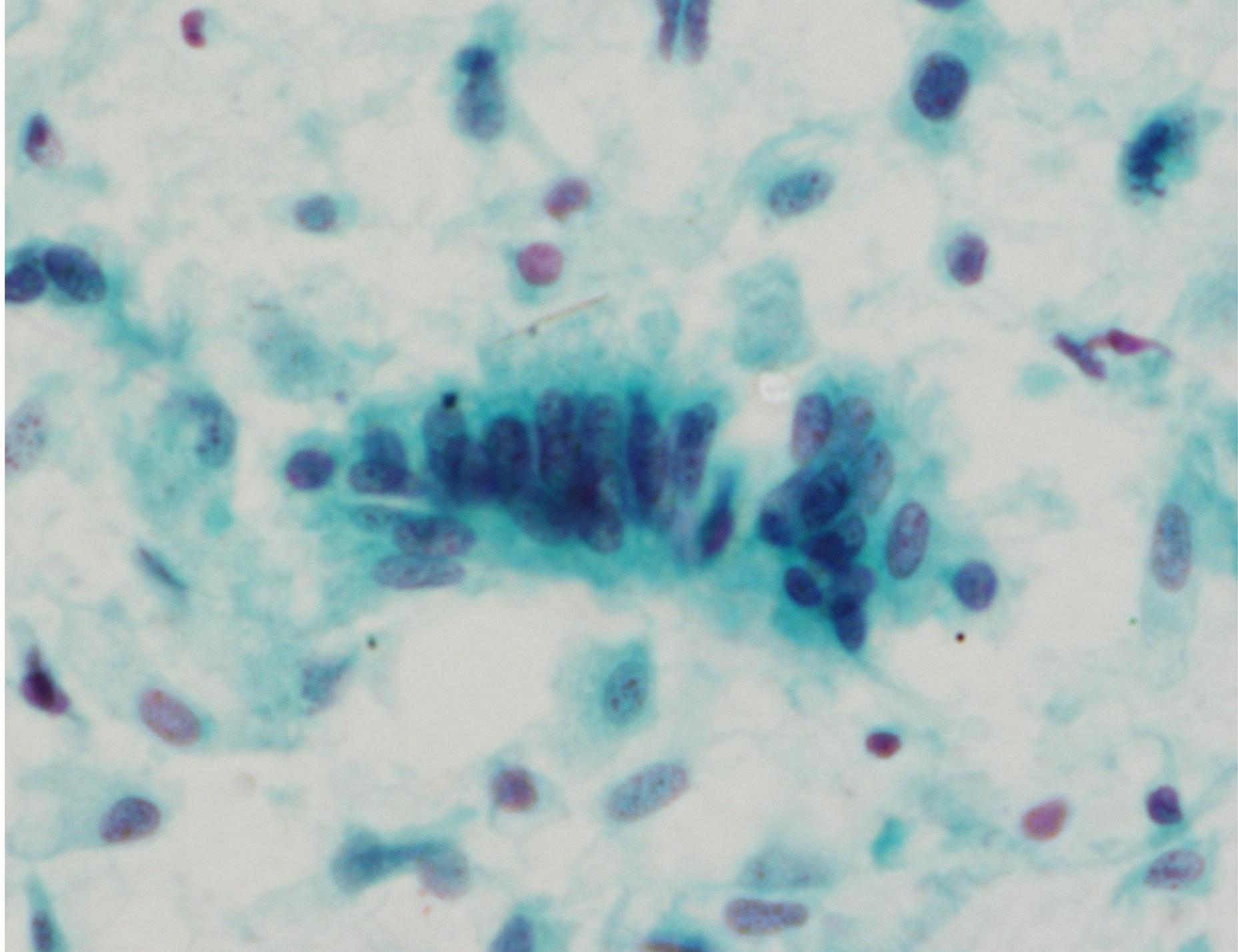

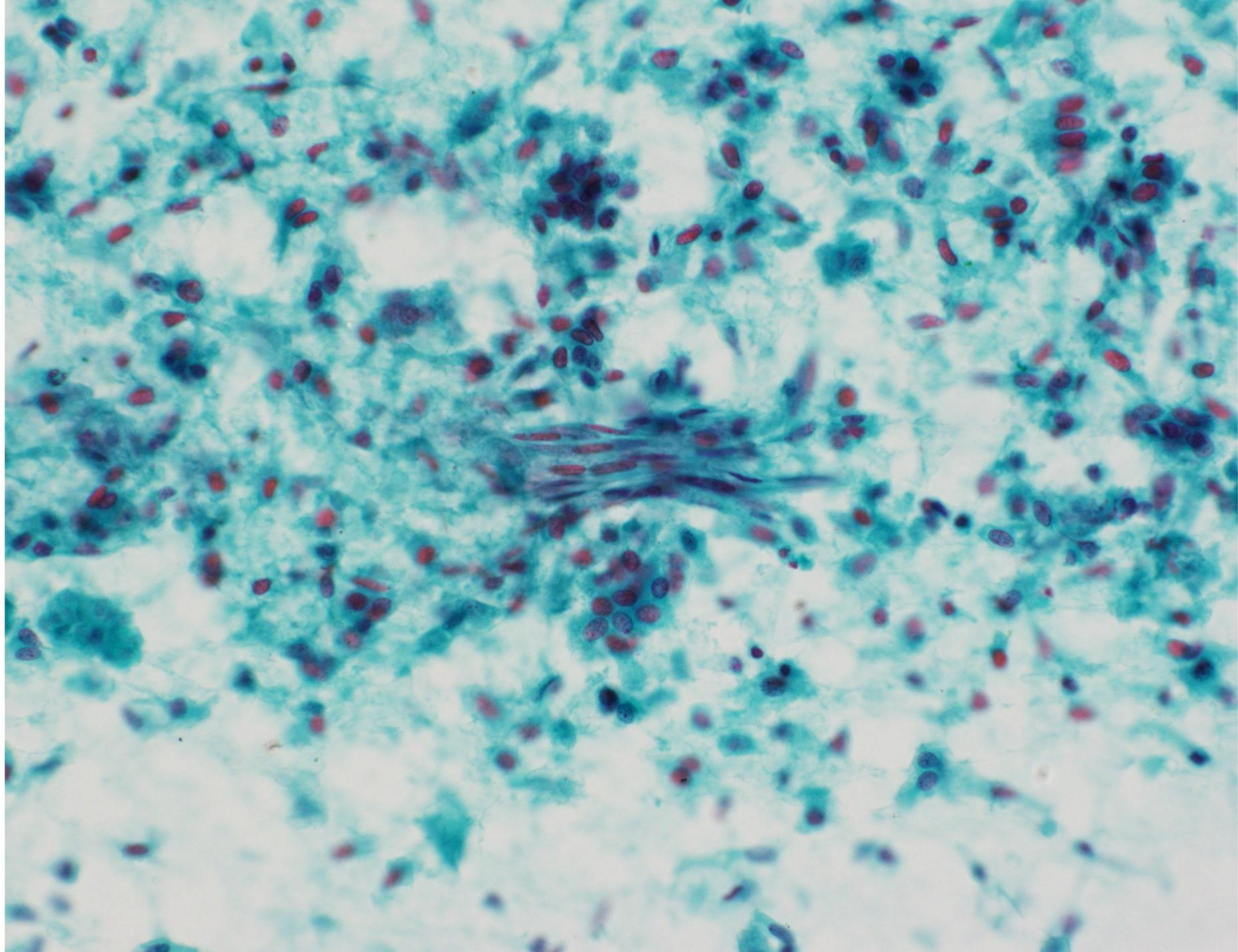

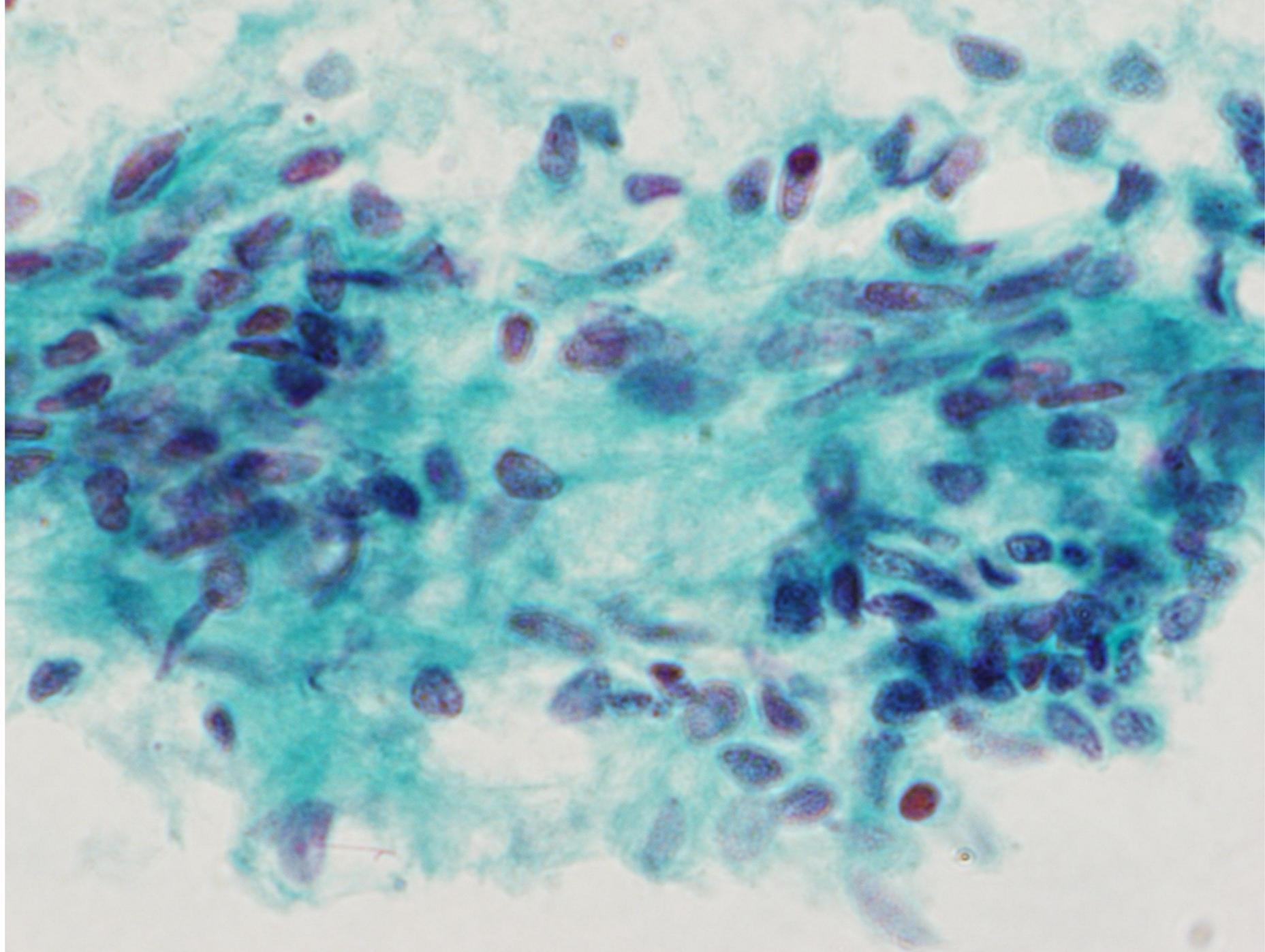

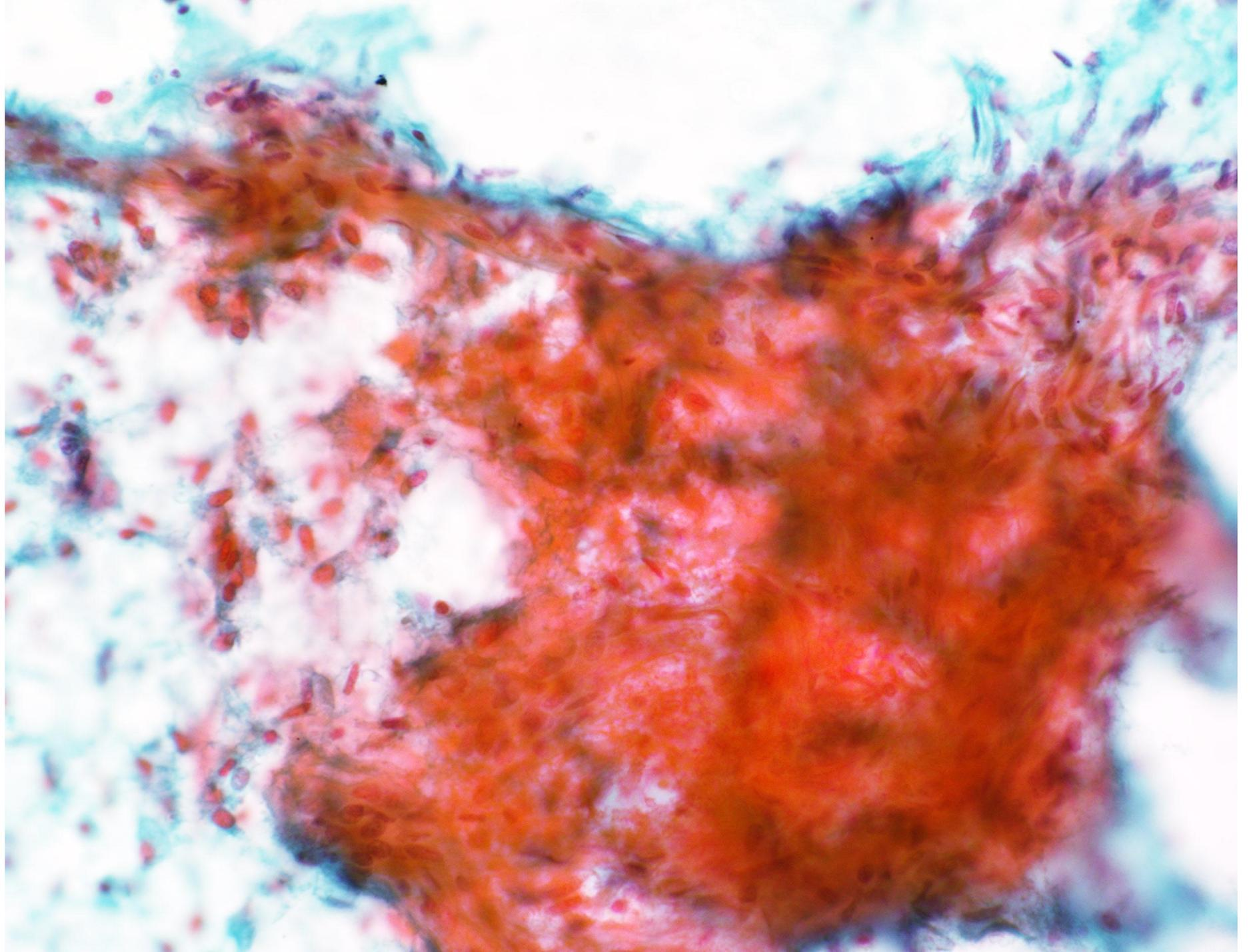

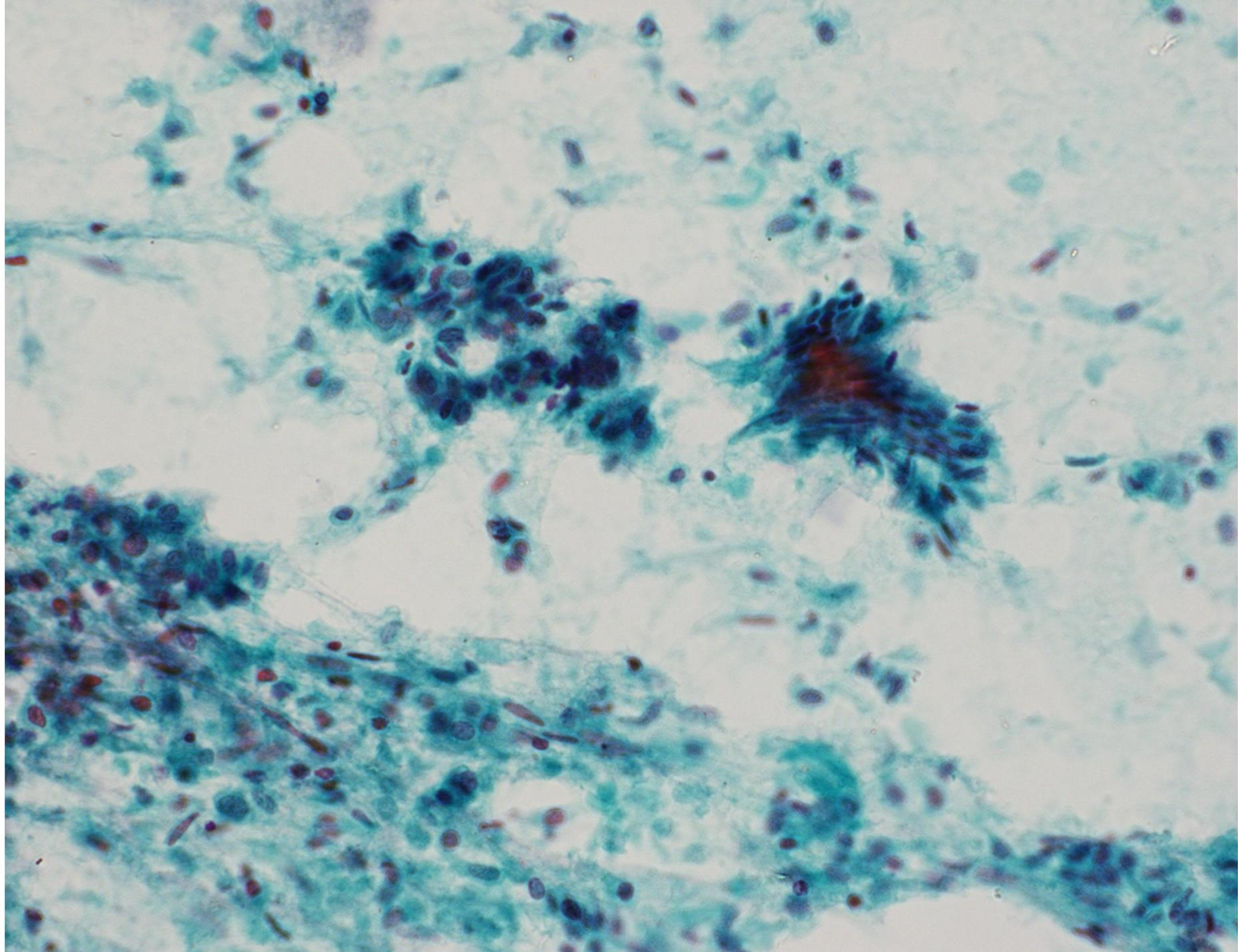

推定組織型は次のうちどれか？

1. 梗塞を伴った乳頭腫
2. 腺筋上皮腫
3. 葉状腫瘍
4. 浸潤性乳管癌、scirrous type
5. 紡錘細胞癌